



Bithalamic Infarct Revisited: Clinical, Imaging, Neuropsychological Profile and Prognosis

Thierry Adoukonou^{1,2,*}, Mendinatou Agbétou², Raphaël Kaboré¹, Frédéric Faugeras¹, Francisco Macian-Montoro¹, Jean-Michel Vallat¹, Laurent Magy¹

¹Service de Neurologie CHU Limoges, Limoges, France

²Unité d'Enseignement et de Recherche de Neurologie, Faculté de Médecine Université de Parakou, Parakou, Benin

Email address:

adoukonouthierry@yahoo.fr (T. Adoukonou)

*Corresponding author

To cite this article:

Thierry Adoukonou, Mendinatou Agbétou, Raphaël Kaboré, Frédéric Faugeras, Francisco Macian-Montoro, Jean-Michel Vallat, Laurent Magy. Bithalamic Infarct Revisited: Clinical, Imaging, Neuropsychological Profile and Prognosis. *Clinical Neurology and Neuroscience*. Vol. 4, No. 3, 2020, pp. 44-50. doi: 10.11648/j.cnn.20200403.11

Received: June 8, 2020; Accepted: June 19, 2020; Published: July 4, 2020

Abstract: The bilateral thalamic infarcts are a particular entity by their clinical presentations, neuropsychological, etiologic and prognostic. We report here the presentations of 19 consecutive cases collected at University Teaching Hospital of Limoges. All patients underwent clinical evaluation, neuropsychological (only some of them), a diagnostic imaging and a full workup. A follow-up was performed for certain patients. These 19 patients including 11 women, mean age 65.6 years (+/- 14.0 years), 13 were hypertensive. Clinically 84.2% had oculomotor disorders and 73.7% of vigilance disorders. Seven patients had motor problems that have persisted for two days in one. In territorial terms, 17 had bilateral paramedian infarction including 10 with a stem associated injury; 1 patient had a heart attack in the paramedian and tubero-thalamic territory and the last patient had tubero-thalamic and thalamo-geniculated infarction. On the etiological among the stroke patients bithalamic paramedian, 9 patients had a disease of the small arteries and March 1 cardioembolic infarction. Neuropsychological disorders in patients examined were marked by disorder of episodic memory, working, executive dysfunction, speech disorders. After a mean follow up of 35 months and among all patients with bilateral thalamic stroke 5 patients had died. Our series confirms some data in the literature on the evolution of these heart attacks and suggests that they are mainly topography paramedian, due to small artery disease and have a particular neuropsychological outcome.

Keywords: Bithalamic, Stroke, Neuropsychology

1. Introduction

The first anatomic-clinical descriptions of thalamic infarcts have been made for more than a century [1]. The interest in their description lies in the particularity of the arterial vascularization of the thalamus [2] with a polymorphism of their different vascular syndromes [3]. Although unilateral thalamic infarctions are common, bilateral thalamic attacks are rare. Pure thalamic infarction accounts for approximately 1.9% of cerebral infarctions [4]. Bilateral infarction accounts for only 0.6% [5]. Several clinical pictures have been reported in relation to bilateral thalamic infarction [6-8]. Compared to unilateral thalamic infarction, bilateral thalamic infarction has a worse prognosis because of the neuropsychological disorders

and cognitive sequelae that they generate [7, 9, 10-13]. Their diagnosis, previously based on anatomic-clinical data, is made easier with the use of CT-scan and especially cerebral magnetic resonance imaging (MRI).

We report a consecutive series of 19 patients with documented bilateral thalamic infarction.

We aimed to describe the different clinical presentations, the radiological aspects, the neuropsychological profile and the prognosis of these infarcts.

2. Methods

2.1. Type of Study

This is a retrospective descriptive study of consecutive

cases of documented bithalamic cerebral infarction at imaging.

2.2. Patients

From the admission register of the neurology department of the University Hospital of Limoges from January 1st, 2002 to July 31st, 2009, we selected all the patients hospitalized for a cerebrovascular accident. All patients with recent and simultaneous thalamic bilateral infarction documented with cerebral imaging (CT or MRI) are included in this study regardless of clinical presentation and outcome.

2.3. Evaluation

A clinical evaluation was performed in all patients at admission with a detail of the neurological examination on the disorders of the vigilance, oculomotors, sensitive, a detailed neuropsychological evaluation was carried out in the patients able to benefit from it by a neuropsychologist and evaluated disorders of working memory, episodic memory, language, executive functions and other cognitive functions.

Cerebral MRI was performed in all patients with no contraindications. It was performed by using a Siemens 1.5 Tesla machine and included diffusion (DWI), FLAIR, T1 and T2 sequences and T2 * gradient echo sequence. A TOF (Time-of-flight) sequence was performed at the same time for a study of the Willis polygon. In parenchymal sequences, thin sections 5 mm thick were made. In the presence of a contraindication to MRI, a CT scan was performed to confirm the diagnosis.

The etiological assessment included:

- a) Electrocardiogram (EKG).
- b) Doppler ultrasound of supra-aortic arteries.
- c) A biological assessment: glycaemia, electrolyte count, urea creatinine, blood count, hemostasis assessment.

Depending on the case, the etiological assessment was completed by a cardiac echocardiography (transthoracic or trans esophageal), a continuous ECG recording of 24h and an angio-MRI of the supra-aortic trunks with injection of contrast medium or a cerebral arteriography.

2.4. Data Collection

Clinical data collected included age, sex, symptoms, neurological deficit as assessed by NIHSS score, Mini Mental State Examination (MMSE). Vascular risk factors were also collected: high blood pressure (antihypertensive medication or blood pressure above 140 / 90mmHg before hospitalization); diabetes (fasting glucose > 1.26g / l or concept of taking antidiabetic treatment), hypercholesterolemia (total cholesterol > 6.5mmol / l or taking lipid-lowering agent), smoking, coronary history (myocardial infarction, angina, coronary revascularization) history of stroke or transient ischemic attack; atrial fibrillation).

The etiological classification adopted was TOAST [14].

Imaging was reviewed by a neuroradiologist, blinded to

clinical data, to classify infarcts: the location of each side according to the territory concerned (anterior or tuberothalamic, paramedian, infero-lateral or thalamo-geniculated, posterior or posterior choroid) according to the classification adopted by Bogousslavsky *et al.* [7].

Neuropsychological assessment data were collected and classified according to the classical pattern described in the literature [7].

The follow-up data were collected: to become, the RANKIN score modified at the hospital discharge, as well as remotely. For this purpose, all patients, their relatives (parents) or doctor as appropriate were recalled to specify the monitoring data.

2.5. Data Analysis

Data was processed and analyzed with SPSS 8.0 software. Given the small size of the sample, a descriptive analysis was performed with the qualitative variables their percentage and for the quantitative variables their mean with standard deviation.

3. Results

3.1. General Data

From January 1, 2002 to July 31, 2009, 3,027 patients were hospitalized in the ward for an ischemic stroke. Of these cases, nineteen patients had a recent, simultaneous, bithalamic infarction, which was documented by brain imaging. The bithalamic infarct represented 0.63% of all ischemic stroke. There are 11 women and 8 men. They were 32 to 81 years old with an average age of 65.6 +/- 14.0 years. The frequency of risk factors was: 68.5% for high blood pressure, 15.8% for diabetes, 15.8% for smoking, 63.2% for dyslipidemia 15.8% for atrial fibrillation and one patient (5.3%) had a history of myocardial infarction.

3.2. Clinical Presentation

Clinically, oculomotor disorders and vigilance disorders (ranging from drowsiness to coma) were the most common signs. The diagnosis time of infarction ranged from 0 to 120 hours with an average of 27.4 hours +/- 35.4. Seven patients had motor hemiparesis disorders, which decreased in 6 of them in a few hours and in two days for one). The frequency of clinical signs is summarized in Table 1.

3.3. Topography

Topographically 17 patients had bilateral paramedian infarction, 10 of which had an associated mesencephalic lesion; 1 patient had an infarct in the paramedian and tuberothalamic territory and the last patient had a tuberothalamic and thalamogeniculate infarction. The figures 1, 2 and 3 showed some example of this data.

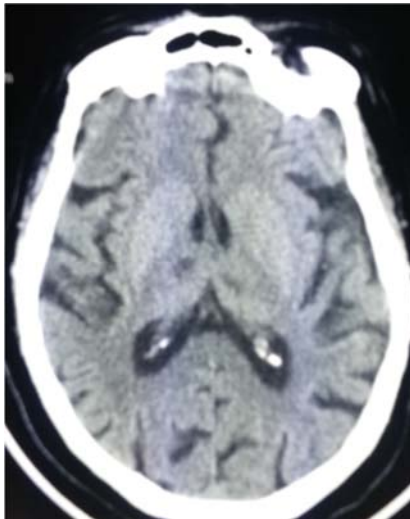

Figure 1. Cerebral CT-scan of patient with tubero-thalamic and paramedian infarction.

Cerebral CT without injection showing right tuberothalamic hypodensity and left paramedian hypodensity.



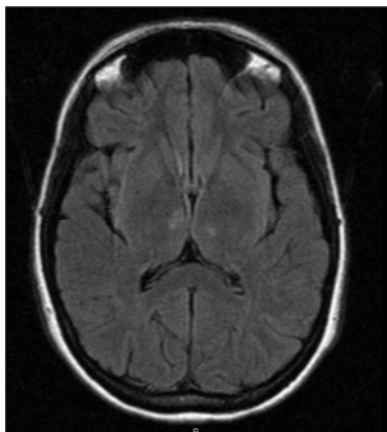

A

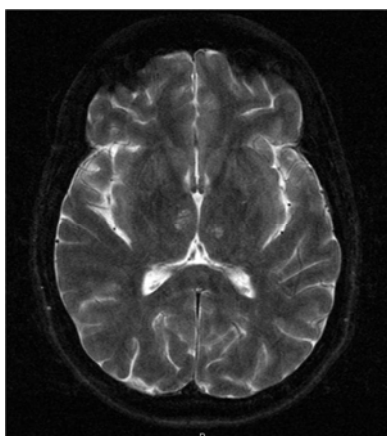

B

Figure 2. Cerebral MRI of the patient with thalamogeniculiculate and tuberothalamic infarction.

A: FLAIR sequence showing two thalamic hypersignals one in left thalamogeniculiculate and the other in right tuberothalamic.

B: T2 sequence showing the same lesions.



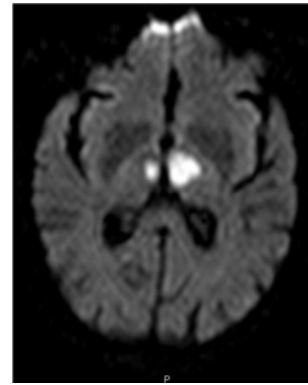

A



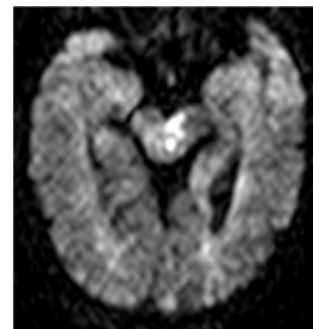

B



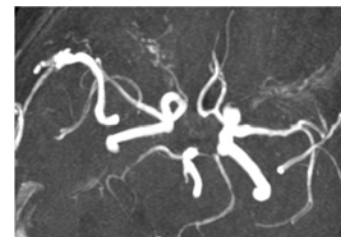

C



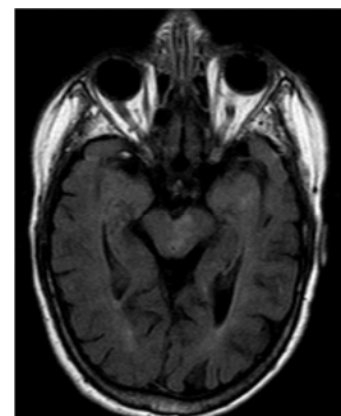

D

Figure 3. Cerebral MRI of Patient 3 with bilateral paramedian infarction associated to mesencephalic infarction.

A: diffusion sequence showing bilateral paramedian bithalamic infarction.

B: diffusion sequence showing left mesencephalic infarction.

C: 3D TOF sequence showing a discrete hypoplasia of the P1 segment of the left posterior cerebral artery.

D: FLAIR sequence showing left mesencephalic lesion.

Table 1. Frequency of the signs of the 19 patients.

Signs	Number	Percentage (%)
Oculomotor disorders	16	84.2
Drowsiness	14	73.7
Coma	14	73.7
Hemiparesis	7	36.8
Ataxia	3	15.8
Confusion	3	15.8
Behavioral disorders	2	10.5
Sensory signs	1	5.3
Hallucinations	1	5.3
Risk factors		
Hypertension	13	68.5
Diabetes mellitus	3	15.8
Tobacco use	3	15.8
Dyslipidaemia	12	63.2
Atrial Fibrillation	3	15.8
History of Myocardial infarction	1	5.3
Etiologies		

Signs	Number	Percentage (%)
Small Vessels disease	9	47.4
Cardioembolic	3	15.8
Atherosclerosis	2	10.5
Other causes	1	5.3
Unknown	4	21.0

3.4. Etiologies

According to the classification adopted, they are dominated by the disease of small arteries: 9 (47.4%), 3 patients had a cardioembolic origin (15.8%) and 2 atherosclerosis (10.5%). In 4 patients the etiology was indeterminate (21.1%). Another (5.3%) had another cause of cerebral infarction.

The clinical and etiological characteristics of patients with bilateral paramedian infarction are summarized in Table 2 and the presentations of each patient in Table 3.

Table 2. Pattern of the 17 patients with bilateral paramedian infarction

	NUMBER	PERCENTAGE (%)
SEX (male)	7	41.2
Risk factors		
Hypertension	11	64.7
Diabetes mellitus	3	17.6
Tobacco	2	11.8
Dyslipidaemia	12	70.6
CLINICAL SIGNS		
Drowsiness	14	82.4
Coma	13	76.5
Oculomotors disorders	14	82.4
Motor weakness	6	35.3
Behavioural disorders	2	11.8
Sensory signs	1	5.9
Ataxia	2	11.8
AETIOLOGIES		
Atherosclerosis	2	11.8
Small vessels Diseases	9	52.9
Cardio-embolic	3	17.6
Other cause	1	5.9
Unknown	2	11.8
RANKIN ON DISCHARGE		
0	2	11.8
[1-2]	10	58.8
3	1	5.9
4	2	11.8
Death	2	11.8

Table 3. Main characteristics of each patient with paramedian infarction.

N°	Patient, Age, sex	Risk factors	Disorders of vigilance	Motor signs	Ataxia	Oculomotor signs	Other signs	Aetiologies	Follow-up (months)
1	1/64/M	Tobacco, Hchol	drowsiness, coma	R +, L +	-	III L	-	SVD	57
2	2/81/F	DM; HTA, Hchol	drowsiness, coma	R -, L -	Left Ataxia	Ptosis Left Bilateral Mydriasis Paralysis of verticality,	Bilateral BBK	SVD	DCD -
3	3/79/F	HTA, Hchol	drowsiness, coma	-	-	Bilateral myosis, Ptosis L, VI L	-	Atherosclerosis	7
4	4/72/F	HTA, Hchol	Coma	-	Ataxia	Parinaud syndrom, R	apraxia	SVD	19
5	5/68/F	DM, Hchol	drowsiness for 12 days	Upper limb R	-	Discreet myosis	Thalamic Astasia	Unknown	DCD
6	6/77/M		drowsiness 2hours			III R, myosis	Dysautonomia, bradycardia	Unknown	9
7	7/44/M	HTA, Hchol	-	-	-	Left III, mydriasis L>R		SVD	192
8	8/66/F	HTA, Hchol	drowsiness			Left Hemi-negligence	Hypophonia	SVD	
9	9/71/F	HTA, Hchol	drowsiness	R+/L-	-	Mydriasis L>R	Visual	SVD	36

Nº	Patient, Age, sex	Risk factors	Disorders of vigilance	Motor signs	Ataxia	Oculomotor signs	Other signs	Aetiologies	Follow-up (months)
10	10/52/M	Tobacco	drowsiness 1 day			Bilateral myosis	hallucinations Facial paralysis R	SVD	
11	11/38/M	Hchol	drowsiness			Paralysis of Verticality		Other	59
12	12/66/F	AC/FA	drowsiness 20 days	R+, L+, Upper limb		Anisocoria0 R>L		Cardioembolic	94 DCD
13	13/73/F	HTA, Hchol	drowsiness, 72hours	-			-	SVD	6
14	14/75/M	HTA Angina		R-, L+		Bilateral mydriasis	BBK R	Cardioembolic, AF	22, DCD
15	15/79/F	HTA AC/FA	drowsiness					Cardioembolic	
16	16/76/F	HTA	Coma	R-, L+		Anisocoria R>L		Atherosclerosis	2, DCD
17	17/77/F	HTA, Hchol	drowsiness, coma, 6hours	R-, L+	-	III R		SVD	30

M: Male, F: Female, HTA: Arterial Hypertension,, R=Right, L: left, III: oculomotor nerve, IV: 4Th cranial nerve, BBK Babinski sign, SVD: Small Vessels Disease, AF: atrial fibrillation, DCD: Dead, Hchol: hypercholesterolemia DCD=deceased, DM: diabetes mellitus.

3.5. Special Cases

The patient with a left paramedian infarction associated with a right tuberothalamic infarction was a 49-year-old man, hospitalized hypertensive for rapid onset of vigilance disorder with mydriasis of the left eye. The evolution is marked by a rapid worsening of the picture with increased alertness disorders and a decerebration reaction requiring intubation and artificial ventilation followed by a tracheotomy. The evolution was marked by a progressive awakening and a quadriparetic patient with a disappearance of mydriasis and appearance of a ptosis of the right eye. This patient had a normal cerebral perfusion scintigraphy. The patient became bedridden and died 57 months later. To note the presence on the brain scanner of this patient of the associated protuberant and peduncular lesions.

The patient with lesions in the right thalamo-geniculated and left tubero-thalamic territories was 32 years old, with the only history of 10-pack smoking. She was hospitalized for a diplopia of the left eye with a significant decrease in painless visual acuity. She presented on examination vertical diplopia, an attack of the left common oculomotor nerve with disorders of the convergence without intrinsic attack. Explorations for inflammatory pathology (lumbar puncture, visual evoked potentials, cerebral MRI) were negative. MRI brain confirmed the diagnosis of bithalamic infarction with associated mesencephalic involvement. Etiological investigations (transesophageal echocardiography, holter-ECG, Ultrasound imaging of the vessels of the neck, thrombophilia assessment and cerebral arteriography) were non-contributory. The evolution was marked by a complete

recovery in 3 weeks. After 30 months of follow-up, the patient presented no recurrence and no sequelae.

3.6. Neuropsychological Profile

Five patients with paramedian bithalamic stroke had a detailed neuropsychological assessment. These are patients 4, 7, 8, 9, 17.

The patient 4 had a 9/30 MMSE, episodic, autobiographical, work-related memory disorders, significant executive dysfunction, and visuospatial disorders. She also had an important lack of word as well as reflexive, visuo-constructive and ideomotor apraxia. She was also depressed.

The patient 7 had an alteration of subcortical episodic memory, a decrease in verbal fluency with a lack of the word, and was somewhat psychomotor retarded.

Patient 8 had a MMSE at 20/30, some episodic memory disorders with anterograde amnesia, verbal spontaneity as well as perseveration phenomena.

The patient 9 had episodic memory disturbances with discrete disturbances of working memory, verbal and visual memory. There was also an executive dysfunction with perseverations, a reduction of verbal fluency, a lack of words with semantic paraphasia. She was easily irritable.

The patient 17 had an overall impairment of memory including episodic memory, working memory. There was also temporo-spatial disorientation, athymhormy, indifference and verbal spontaneity, joviality sometimes alternating with apathy. The executive dysfunction was very marked. The language was disturbed with semantic paraphasies unrelated to the images. It presented significant visuospatial disorders with constructive apraxia. The data in this report are summarized in Table 4.

Table 4. Neuropsychological pattern of five patients who underwent neuropsychological examination.

Patients	Memory	Executive function	Visuo-spatial disorders	Language	Praxia	Psychologic disorders
8	EM++	++	-	+/-	-	-
4	EM/WM/AM++	+++	++	+	C/IM+	-
9	EM/WM+	++	-	+	-	Irritable
7	EM++	+	-	+/-	-	Slowed
17	Globale, WM++	+++	+++	+	C+	Apathy, frontal

WM: work memory, EM: Episodic Memory, AM: autobiographic memory, C: constructor, IM: ideomotor; + minor disturbance, ++ important disturbance, +++ very important disturbance.

3.7. Prognosis and Becoming of Patients

Complete follow-up was performed in 14 patients with follow-up duration ranging from 2 to 94 months after cerebral infarction. The median follow-up was 33 months. At the time of discharge 66.7% of the patients were independent (RANKIN<2). No recurrence was observed during follow-up.

At the end of the follow-up, 5 patients died after an average follow-up of 35 months.

4. Discussion

Our study reports the clinical, radiological and neuropsychological pattern of 19 consecutive patients with bithalamic ischemic stroke. The bilateral paramedian location was the most common with 89.5% of patients. Etiologically it was mainly small artery disease. However, this study has some limitations inherent to retrospective studies such as lack of data for some patients (especially neuropsychological), non-regular monitoring of all patients. In our series, the most commonly observed clinical signs were oculomotor disorders and vigilance disorders (from drowsiness to coma). This frequency of vigilance disorders was previously reported by many authors in paramedian infarcts [6, 8, 15]. These disorders of alertness were all the more severe as mesencephalic involvement was associated. This alteration of vigilance is related to the alteration of the ascending activating reticular formation and its cortical projections through intra-laminar thalamic nuclei [16]. Oculomotor disorders were also common in our patients. According to several authors, these disorders could be explained by an impairment of the supranuclear pathways of oculomotricity and / or at the level of the posterior longitudinal strip or even by mesencephalic involvement [3].

Vascular most (89.5%) of myocardial infarctions were in the bilateral paramedian territory. This frequency is well above the 50% reported by Kumral *et al.* [5] in their series of 16 patients. The paramedian character of the bithalamic infarction is the consequence of the vascularization of the thalamus. Infarctions in the bilateral paramedian territory can be explained by the occlusion of the paramedian arteries of the thalamus (from the P1 segment of the posterior cerebral artery) when these two arteries are born from a single pedicle, which is the case in a third of subjects. Sometimes, in the absence of a tubero-thalamic artery arising from the posterior communicating artery, the territory supported by this artery becomes vascularized by the paramedian artery of the thalamus, whose occlusion then generates ischemia and greater clinical signs. Etiologically, small artery disease was most commonly found in our series with more than half of all patients. This frequency is below 62.5% (10/16) of small artery disease reported by Kumral *et al.* [5]. This high frequency is reported by most authors [5, 17]. However, in their series of 12 patients with combined thalamic infarction (polar and paramedian) with 3 cases of paramedian, Perren *et al.* [18] report only one case of small artery disease.

On the neuropsychological level only five patients had benefited from a detailed assessment. This is inherent in the retrospective collection of data and the lack of a protocol dedicated to the study of these patients. However some relevant information can be learned. All patients tested had memory problems and more frequently episodic memory and / or working memory. The memory disorders so frequently reported in the literature are related to involvement of the mamillo-thalamic tract (Vicz d'Azyr beam) [3, 5, 8] as well as nuclei of the anterior thalamus (involved in the Papez circuit), especially when the tubero-thalamic territory is affected causing long-term memory problems [19] but also anterograde and retrograde memory disorders as well as confabulations [20, 21]. Cases of Korsakoff syndrome have been reported with thalamic and even bithalamic infarcts [22]. In the case of paramedian infarction, these memory disorders seem to be related to a disconnection of the tonsils and dorso-median nuclei of the thalamus. The five patients tested had executive dysfunction. This has been reported by some authors [23-25]. And according to Van der Werf *et al.* [20] an impairment of at least two nuclei seems necessary to observe executive dysfunction. This could account for the frequency of a dysexecutive syndrome in all patients tested in our series who all have a bithalamic infarction. In addition anatomical studies have shown connections between certain thalamic nuclei and the prefrontal cortex explaining an executive dysfunction in bilateral thalamic lesions [26], which would be related to a fall in blood flow in the prefrontal cortex [27]. It would have been more interesting to test all the patients but the retrospective character of the study did not allow us to affirm the constancy of the memory disorders and the dysexecutive syndrome constituting the classic thalamic dementia.

5. Conclusion

Bithalamic infarctions are mainly of paramedian topography and are mainly manifested by disturbances of alertness (all the more so because there is an associated peduncular localization), as well as oculomotor disorders. Small artery disease is the main etiology in our series. Neuropsychologically, memory and executive function disorders are the disorders found consistently in all patients tested. These data are comparable to data in the literature and suggest that the prognosis of bithalamic infarction is mainly neuropsychological.

Conflict of Interest

All authors declared no conflict of interest regarding this manuscript.

References

- [1] Dejerine J, Roussy G. Le syndrome thalamique. *Rev neurol* 1906; 14: 521-32.

- [2] Percheron G. Les artères du thalamus humain. Les artères choroïdiennes. Etude macroscopique des variations individuelles et systématisation. *Rev Neurol (Paris)* 1976; 132: 309-24.
- [3] Schmahmann JD. Vascular syndromes of the thalamus. *Stroke*. 2003; 34 (9): 2264-78.
- [4] Carrera E, Michel P, Bogousslavsky J. Anteromedian, central, and posterolateral infarcts of the thalamus: three variant types. *Stroke*. 2004; 35 (12): 2826-31.
- [5] Kumral E, Evyapan D, Balkir K, Kutluhan S. Bilateral thalamic infarction. Clinical, etiological and MRI correlates. *Acta Neurol Scand*. 2001; 103 (1): 35-42.
- [6] Monet P, Garcia PY, Saliou G, Spagnolo S, Desblache J, Franc J, Vallée JN, Deramond H, Lehmann P. Bithalamic infarct: is there an evocative aspect? Radioclinical study. *Rev Neurol (Paris)*. 2009; 165 (2): 178-84.
- [7] Bogousslavsky J, Regli F, Uske A. Thalamic infarcts: clinical syndromes, etiology and prognosis. *Neurology* 1988; 38: 837-48.
- [8] Bogousslavsky J, Regli F, Delaloye B, Delaloye-Bischof A, Assal G, Uske A. Loss of psychic self-activation with bithalamic infarction. Neurobehavioural, CT, MRI and SPECT correlates. *Acta Neurol Scand*. 1991; 83 (5): 309-16.
- [9] Gentilini M, De Renzi E, Crizi G. Bilateral paramedian thalamic artery infarcts: report of eight cases. *J Neurol Neurosurg Psychiatry* 1987; 50: 900-9.
- [10] van Domburg PH, ten Donkelaar HJ, Notermans SL. Akinetic mutism with bithalamic infarction. Neurophysiological correlates. *J Neurol Sci*. 1996; 139 (1): 58-65.
- [11] Carrera E, Bogousslavsky J. The thalamus and behavior. *Neurology* 2006; 66: 1817-23.
- [12] Koutsouraki E, Xiomerisiou G, Costa V, Baloyannis S. Acute bilateral thalamic infarction as a cause of acute dementia and hypophonia after occlusion of the artery of Percheron. *J Neurol Sci*. 2009; 283 (1-2): 175-7.
- [13] Engelborghs S, Marien P, Pickut BA, Verstraeten S, De Deyn PP. Loss of psychic self-activation after paramedian bithalamic infarction. *Stroke* 2000; 31 (7): 1762-5.
- [14] Adams HP Jr, Bendixen BH, Kappelle IJ et al. Classification of subtypes of stroke of acute ischemic stroke: definitions for use in a multicenter clinical trial. *Stroke* 1993; 23: 35-41.
- [15] Castaigne P, Lhermitte F, Buge A, Escourolle R, Hauw JJ, Lyon-Caen O. Paramedian thalamic and midbrain infarct: clinical and pathological study. *Ann Neurol* 1981; 10: 127-48.
- [16] Petit H, Rousseaux M, Clarisse J, Delafosse A. Oculocephalomotor disorders and thalamo-subthalamic infarction. *Rev Neurol* 1981; 137: 709-22.
- [17] Ocariz MNS, Nader JA, Santos JA, Bautista M. Thalamic vascular lesions. Risk factors and clinical course and infarcts and hemorrhages. *Stroke* 1996; 27: 1530-6.
- [18] Perren F, Clarke S, Bogousslavsky J. The syndrome of combined polar and paramedian thalamic infarction. *Arch Neurol*. 2005; 62: 1212-1216.
- [19] Aggleton JP, Saunders RC. The relationships between temporal lobe and diencephalic structures implicated in anterograde amnesia. *Memory* 1997; 5: 49-71.
- [20] Van der Werf YD, Witter PM, Uylings HBM, Jolles J. Neuropsychology of infarctions in the thalamus: a review. *Neuropsychologia* 2000; 38: 613-27.
- [21] Bogousslavsky J, Regli F, Assal G. The syndrome of unilateral tuberothalamic artery territory infarction. *Stroke* 1986; 17: 434-441.
- [22] Cole M, Winkelman MD, Morris JC, Simon JE, Boyd TA. Thalamic amnesia: Korsakoff syndrome due to left thalamic infarction. *J Neurol Sci* 1992; 110: 62-7.
- [23] Ghika-Schmid F, Bogousslavsky J. The acute behavioral syndrome of anterior thalamic infarction: a prospective study of 12 cases. *Ann Neurol* 2000; 48: 220-227.
- [24] Sandson TA, Daffner KR, Carvalho PA, Mesulam MM. Frontal lobe dysfunction following infarction of the left-sided medial thalamus. *Arch Neurol* 1991; 48: 1300-3.
- [25] Daum I, Ackermann H. Frontal-type memory impairment associated with thalamic damage. *Int J Neurosci* 1994; 77: 187-198.
- [26] Williams PL, Warwick R, Dyson M, Bannister LH (eds) *Grays Anatomy*. Thirty seventh ed. Churchill Livingstone, Edinburgh, London, Melbourne and New York 1989; 999-1004.
- [27] Levasseur M, Baron JC, Sette G, Legault-Demare F, Pappata S, Mauguier F, Benoit N, Tran SD, Degos SD, Laplane D, Mazoyer B. Brain energy metabolism in bilateral paramedian thalamic infarcts. A positron emission tomography study. *Brain* 1992; 115: 795-807.